

COVID-19: A Systematic Review of the Mechanisms of Injury to the Central Nervous System This Far

Laura Loeb¹ Paulo Afonso Mei^{1,2}

ABSTRACT

2019-nCoV (COVID-19) is a single-stranded, positive-sense, encapsulated betacoronavirus, and continues to spread throughout the world. Various neurological symptoms, ranging from mild to fatal, are continuously reported, raising the importance of a better understanding of the mechanisms through which 2019-nCoV invades and harms the central nervous system (CNS). A systematic review was performed using 18 articles and it was concluded that there is strong evidence supporting the link between 2019-nCoV and nervous damage, and that there are at least three means by which it may directly enter the CNS, and three by which it may cause indirect harm to the CNS.

Key Words: SARS-CoV-2, COVID-19, 2019-nCoV, central nervous system, neurological aspects, mechanisms of invasion, mechanisms of injury.

INTRODUCTION

On December of 2019, a distinct form of coronavirus was reported in Wuhan, China, after several people reported to health facilities with severe pneumonia of unknown origin. Genetic analysis of viral particles obtained from respiratory tract samples from affected patients revealed the existence of a new betacoronavirus, dados da produção named 2019 novel coronavirus (2019nCoV) or severe acute respiratory syndrome coronavirus type 2 (SARS-CoV-2), given its genetic similarity to SARS-CoV, which had its outbreak in 2002 [1].

2019-nCoV belongs to the Coronaviridae family, composed of positive-sense, single stranded enveloped, RNA viruses which exhibit a crown-like appearance due to the expression of certain surface proteins [1]. Besides 2019-nCoV, which belongs to the β genera, six other coronavirus strains are known to infect humans: HCoV-

NL63 and HCoV-229E (from the ß genera), and HCoV-OC43, HCoV-HKU1, SARS-CoV, and MERS-CoV, (from the ß genera). In addition, like SARS-CoV, 2019-nCoV expresses spike proteins on its envelope that bind to the angiotensin conversion enzyme receptors type 2 (ACE2), expressed in various tissues.

Although many patients display only respiratory signs of infection, mild and severe neurological symptoms are becoming increasingly recognized as an effect of 2019nCoV: one study reported the development of neurological symptoms or conditions in more than one third of infected patients [3], raising our attention on the virus' potential to harm the central nervous system (CNS), worsen pre-existing neurological conditions, or lead to long term neurological damage. With these concerns under consideration, we performed a systematic review of the proposed mechanisms of invasion and injury to the CNS by 2019-nCoV.

¹Faculdade de Medicina São Leopoldo Mandic, Campinas, Brazil.

²University of Campinas - UNICAMP, Campinas, Brazil

Como citar este artigo / How to cite this article

Loeb L, Mei PA. COVID-19: A Systematic Review of the Mechanisms of Injury to the Central Nervous System This Far. InterAm J Med Health 2020;3:e202003048.

Methods

We searched for open-access papers published in English from 1971 to 2020. The following key-words were used: SARS-CoV-2, COVID19, 2019-nCoV, SARS-CoV. MERS-CoV. or coronavirus and central nervous system, lungs, cytokine storm, neurotropism, neurological symptoms, neurological complications, neurological disorders, injuries, and invasion mechanisms. The following databases were used: PubMed, PubMed Central, EMBASE, and Google Scholar. More than 30 articles were accessed, and 18 were included.

Results

Neurological symptoms and disorders caused by 2019-nCoV

There seems to be a strong association between 2019-nCoV and the development of mild and serious neurological complications [3]. Although it is not within the scopes of this review to go over details about clinical findings associated to 2019-nCoV, we find it important for the reader to come across some examples before delving into the mechanisms of injury (Figure 1).

Figure 1. The virus can enter the CNS by neuronal retrograde or axonal path, hematogenous path or immune path. Indirect injury can be due to the immune and inflammatory responses, to hypoxia, or to vascular alterations.

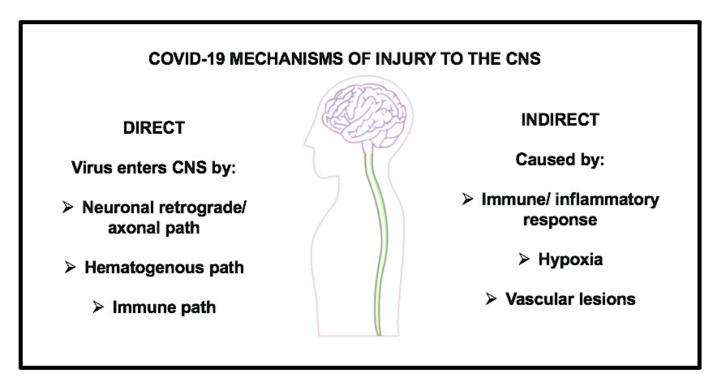

A study performed in Wuhan by Mao et al. [3] noted that in a series of 214 confirmed cases (median age of 52.7, 6 females: 4 males ratio), 78 (36.4%) developed neurological symptoms such as dizziness (36 patients -16.8%), headache (28 patients - 13.1%), skeletal muscle injury (23 patients - 10.7%), altered consciousness (16 patients - 7.5%), dysgeusia (12 patients - 5.6%), anosmia (11 patients - 5.1%), stroke (6 patients - 2.8%), neuralgia (5 patients - 2.3%), unspecified visual impairment (3 patients - 1.4%), and ataxia and seizure (1 patient

each - 0.5%). The study also indicated that neurological manifestations were significantly more prevalent in cases classified as severe and in patients with underlying health conditions such as diabetes and hypertension.

Other alarming consequences associated with 2019-nCoV were registered, such as meningitis, encephalomyelitis, encephalitis, acute necrotizing hemorrhagic encephalopathy and Guillain-Barré [4]. Moriguchi et al. reported the presence of 2019-nCoV RNA in the cerebrospinal fluid sample of a 24-year-old

Evans and Afifi [10] performed unilateral surgical male with aseptic encephalitis [5], and Paniz-Mandolfi et al. reported the presence of 2019-nCoV ablation of the olfactory bulb in mice infected with the specimens in neural and capillary endothelial cells from JHM strain of the Mouse Hepatitis Virus, a member of frontal lobe tissue obtained in post-mortem examination the coronavirus family, by nasal inoculation. Autopsy and of an infected 78-year-old male [6]. analysis by in situ hybridization and emulsion radiography of sagittal slices showed that the ablation partially Mechanisms of Injury prevented infection, as CNS sites proximal to the olfactory connections did not show viral spread in the hemisphere We interpret that 2019-nCoV's mechanisms of injury ipsilateral to the ablation, although the virus was to the CNS may be direct, once evidence shows that viral detected in more distal sites, like the mammillary nuclei particles can enter the CNS [6,7,8,9] or indirect, when and the limbic cortex, suggesting that the virus reached those sites either via contralateral connections with the the injury is caused by exacerbated inflammation in the CNS following viral infection, by the detrimental effects preserved olfactory bulb, and/or by the trigeminal nerve.

of hypoxia caused by lung tissue damage following viral infection, or to other systemic disturbances [11]. It is reasonable, however, to assume that the injury may result from a combination of components.

Direct Injury

It is inferred that direct injury occurs when 2019nCoV specimens are present inside the nervous system. Neuro-invasiveness by coronaviruses has long been documented. In 1981, Gerdes et al. [7] reported autopsies from two Multiple Sclerosis patients, where coronaviruses were isolated and exhibited cross-reactivity with OC43.

There is more than one proposed mechanism through which 2019-nCoV could enter the nervous system: the neuronal retrograde route (in which neurons serve as bridges for viral entry), the hematogenous route (in which viruses in the blood are able to penetrate the blood-brain-barrier and infect CNS structures), and finally, the immune mediated entry (in which immune cells serve as carriers of the virus into the CNS).

Neuronal retrograde path: Baig et al. [8] propose a direct transsynaptic (or transcribial) pathway, in which the inflammatory cells, which can penetrate themselves the blood-brain barrier, and later release the virus in the CSF virus reaches the brain through neurons of the olfactory and the brain tissue [11]. bulb, which is supported by findings of anosmia and hyposmia in a considerable portion of patients. In addition, Indirect Injury an experimental study by Desforges et al. [9] with mice showed that intranasal infection with HCoV-OC43 and Injury mediated by immune and inflammatory cells: SARS-CoV led to the invasion of the nervous system via Neurotropic viruses such as 2019-nCoV can induce an the nasal epithelium, followed by neural dissemination, exacerbated pro-inflammatory state in the CNS, mediated which support the involvement of the olfactory nerve by immune cells, cytokines (chemokines and others), and the early onset of anosmia as an indicator of neural radicals, and other agents [11, 14]. Although these factors invasion by the virus. Moreover, previous works with rats do serve protective and regenerative purposes in the CNS, seem to support this line of thought - In 1990, Perlman,

Hematogenous path: Another probable route for 2019-nCoV into the nervous system is the hematogenous pathway. Paniz-Mondolfi et al., using electronic microscopy, observed viral particles in neural and capillary endothelial cells from frontal lobe tissue obtained from post-mortem examination of a 74-year-old male who expired due to 2019-nCoV complications [6]. In the proposed hematogenous pathway, after infecting the bloodstream, viral particles would invade endothelial cells of the blood-brain-barrier and epithelial cells of the brain-cerebral-spinal-fluid barrier and choroid plexus. The hypothesis that the blood provides an entryway into the CNS is also supported by the fact that the epithelia present in the blood-brain barrier express ACE2 receptors, which serve as a link to the viral spike protein [11], indicating that the penetration of the blood-brain-barrier by 2019nCoV is theoretically possible.

Immune path: A third possibility, supported by the worsening of neurological symptoms observed in patients undergoing a cytokine storm, is the immune-mediated entry of 2019-nCoV into the CNS. In this pathway, instead of binding directly to ACE2 receptors in the blood vessels, the virus is carried into the CNS inside immune or

their exacerbated expression is also associated to most severe cases of 2019-nCoV and to cases which develop neurological complications [11, 12, 14]. Following infection of mice with JHM virus, another neurotropic pathogen, significant chemokine signaling, demyelination injuries in the brain and spinal cord, and axonal degeneration were observed [15].

Moreover, Interleukin-10 elevation before complete pathogen clearance led to persistent inflammation of the CNS, therefore, control of the inflammatory response is crucial to the resolution of the viral infection [17]. Bohmwald et al. [12] confirm that, upon infection with coronavirus, large amounts of interleukins (IL): IL-6, IL-12, IL-15, and tumor necrosis factor alpha (TNF-) are detected. IL-6 is an imperative component of the cytokine storm, which is strongly linked to the most severe cases of infection by 2019-nCoV. Furthermore, Yang et al. reported an exuberant rise in interferon -induced protein 10 (IP-10 or CXCL10, a T cell chemoattractant chemokine), monocyte chemotactic protein-3 (MCP-3) and IL-1 receptor antagonist (IL-1ra) levels in severe cases of 2019-nCoV infection [13]. Skinner et al. also indicated that considerable chemokine signaling from infected cells occurs following viral infection, and that IP-10 levels increases drastically and can be responsible for viral-induced demyelination [15].

Injury caused by hypoxia: Hypoxic injury to the CNS can occur due to 2019-nCoV's extensive damage to the lungs and impairment of gas exchanges [11]. A histopathologic examination of the lung tissue from a 72-year-old man with 2019-nCoV revealed diffuse alveolar damage, pneumocyte type II hyperplasia, intra-alveolar fibrinous exudate, loose interstitial fibrosis, chronic inflammatory infiltrates and damaged, desquamated cells within the alveolar space [18]. When gas exchanges are sufficiently impaired due to these severe histo- and physiological alterations, a state of hypoxia is established, leading to metabolic acidosis, which may cause cerebral vasodilation, swelling of brain cells, interstitial edema, and obstruction of cerebral blood flow [11]. The interstitial edema can lead to intracranial hypertension, which can subsequently lead to gradual deterioration of brain function and stroke [11].

Vascular originated injury: Binding of 2019-nCoV to ACE2 receptors of the blood vessels leads to drastic elevation of the blood pressure and increases the risk of cerebral hemorrhage. Moreover, the expression of ACE2 in the capillary vessel epithelium allows the virus to harm and evade the blood-brain-barrier and to cause significant vascular damage inside the CNS [11].

Discussion

It is clear that 2019-nCoV has an alarming potential to affect the nervous system, and to cause serious illnesses such as seizures, hemorrhagic or ischemic strokes, encephalitis, meningitis, Guillain-Barré Syndrome, and many others. Considering that one study found that more than one third of infected patients developed neurological symptoms, and that 2019-nCov has currently infected more than 4 million people and accounts for more than 280,000 deaths worldwide [15], it is crucial for neurologists and other health professionals, as well as health-care systems and facilities to prepare and be ready to diagnose and treat short-term neurological complications, to implement follow up protocols - once long term complications can also occur – and to further investigate prevention and treatment strategies. For that, a better understanding of the basic virology and pathophysiology of the virus is crucial for optimization of prevention, care and development of efficacious therapies.

Although there are different proposed pathways by which 2019-nCoV may harm the CNS, it remains unclear if one theoretical entryway prevails over the others, and if they may take place concomitantly. Further investigation on how the virus is able to penetrate de boundaries of the CNS is, thus, essential.

In addition, neurological complications were more prevalent in severe cases than in mild ones, reinforcing how imperative neurological assessment is in 2019nCoV patients, especially in those with underlying comorbidities, which tend to manifest more lifethreatening complications.

Conclusion

This review went briefly over the neurological symptoms and conditions caused by 2019-nCoV, and then discussed the direct and indirect ways through which this virus can damage the nervous system. The authors reckon that there is a strong link between various neurological conditions and 2019-nCoV, that there are various mechanisms through which the virus can disrupt the CNS, and extensive research and preparation is still needed to better understand and minimize the neurological damages caused by 2019-nCoV.

REFERENCES

[1] ZHU, Na; ZHANG, Dingyu; WANG, Wenling; et al. A Novel Coronavirus from Patients with Pneumonia in China. 2019. New England Journal of Medicine, v. 382, n. 8, p. 727–733, 2020.

2] BALTIMORE, D. Expression of animal virus genomes. Bacteriological Reviews, v. 35, n. 3, p. 235-241, 1971.

[3] MAO, Ling; JIN, Huijuan; WANG, Mengdie; et al. Neurologic Manifestations of Hospitalized Patients With Coronavirus Disease 2019 in Wuhan, China. JAMA Neurology, 2020. Disponível em: <https://jamanetwork.com/journals/jamaneurology/ fullarticle/2764549>. Acesso em: 25 abr. 2020.

[4] NATH. Avindra, Neurologic Complications of Coronavirus Infections, American Academy 94 n. 21 of Neurology, v. р. 1-2, 2020.

[5] MORIGUCHI, Takeshi; HARII, Norikazu; GOTO, Junko; et al. A first case of meningitis/encephalitis associated with SARS-Coronavirus-2. International Journal of Infectious Diseases, v. 94, p. 55-58, 2020.

[6] PANIZ-MONDOLFI, Alberto; BRYCE, Clare; GRIMES, Zachary; et al. Central Nervous System Involvement by Severe Acute Respiratory Syndrome Coronavirus 2 (SARS CoV-2). Journal of Medical Virology, p. jmv.25915, 2020.

[7] GERDES, J. C.: KLEIN, I.: DEVALD, B. L.: et al. Coronavirus isolates SK and SD from multiple sclerosis patients are serologically related to murine coronaviruses A59 and JHM and human coronavirus OC43, but not to human coronavirus 229E. Journal of Virology, v. 38, n. 1, p. 231-238, 1981.

[8] BAIG, Abdul Mannan; KHALEEQ, Areeba; ALI, Usman; et al. Evidence of the COVID-19 Virus Targeting the CNS: Tissue Distribution, Host-Virus Interaction, and Proposed Neurotropic Mechanisms. ACS Chemical Neuroscience, v. 11, n. 7, p. 995- 998, 2020.

[9] Desforges M, Le Coupanec A, Dubreau P, Bourgouin A, Lajoie L, Dubé M, Talbot PJ. Human Coronaviruses and other

Δ

COVID-19: A Systematic Review of the Mechanisms of Injury to the Central Nervous System This Far

respiratory viroses: nderestimated opportunistic pathogens of the central nervous system> Viruses. 019;12,14.

[10] PERLMAN, Stanley(7)

[11] WU, Yeshun: XU, Xiaolin: CHEN, Zijun: et al. involvement after infection with Nervous system COVID-19 and other coronaviruses. Brain, Behavior, and Immunity, S0889159120303573, p. 2020

[12] BOHMWALD, Karen; GÁLVEZ, Nicolás M. S.; RÍOS, Mariana; et al. Neurologic Alterations Due to Respiratory Virus Infections. Frontiers in Cellular Neuroscience, v. 12, 2018. Disponível em: <https://www.ncbi.nlm.nih.gov/ pmc/articles/PMC6212673/>. Acesso em: 5 maio 2020

[13] YANG, yang et al, Exuberat elevation of IP-10, MCP-3 and IL-1rA during SARSCoV-2 infection is associated with disease severity and fatal outcome. Disponível em: https://doi.org/1 0.1101/2020.03.02.20029975. Acesso em 5 maio 2020.

[14] LUCAS, Sian-Marie et al. The role of Inflammation in CNS Injury and Disease. British Journal of Pharmacologyv. 147.2006.

[15] SKINNER, Dominic et al. Chemokine CXCL10 and Coronavirus-induced Neurologic Disease. Viral Immunology v. 32 n.1 Pp. 25-37.2019 doi: 10.1089/vim.2018.0073

[16] TRANDEM, Kathryn et al. Highly Activated Cytotoxic CD8 T Cells Express Protective IL-10 at the Peak of Coronavirus-Induced Encephalitis. The Journal of Immunology. V.186. 2011. doi:10.4049/jimmunol.1003292.

[17] ZHANG, Huilan et al. Histopathologic Changes and SARS-CoV-2 Immunostaining in The Lung of a Patient With COVID-19. Annals of Medicine v. 172 n.9. 2020. Doi: 10.7326/M20-0533 World Health Organization

[18] WORLD HEALTH ORGANIZATION. World Health Dashboard. Covid Disponível Organization em: <https://covid19.who.int>. Acesso em: 25 abr. 2020